

# #SUCCESSTORY

## Case of Persistent/ Recurrent Bilious Vomiting Managed Successfully at Parul Sevashram Hospital

### Department of Pediatrics

A 3 year old patient presented with complaint of persistent bilious vomiting since birth at Department of Pediatrics, Parul Sevashram Hospital.

On evaluation and abdomen sonography, patient was detected to have Gastric Outlet Obstruction. Patient was also found to have Collapsed Stomach with abrupt narrowing at 2nd and 3rd part of Duodenum; on detailed evaluation through CECT Abdomen and Gastro Graffin Study.

Patient was operated for Laprotomy & Jejunostomy indicating grossly dilated stomach and 1st and 2nd part of Duodenum, an extremely rare condition at this age. Patient was closely monitored by our expert team and was happily discharged on 6th post-operative day without any complication.

## Parul<sup>®</sup> Sevashram Hospital



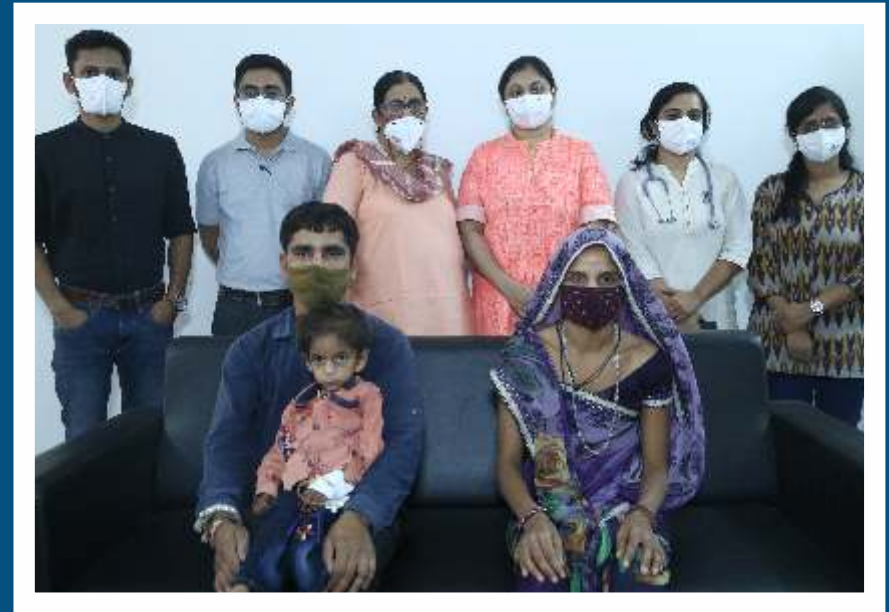

### Treating Doctors :

Dr. Uma Nayak (HOD), Dr. Hemal Dave,  
Dr. Naveen Ganapan, Dr. Nirali Dhivar,  
Dr. Sadhana Tomar, Dr. Nehal Patel

**Operating Surgeon : Dr. Siddhartha Nayak**