

Department of Neurosurgery



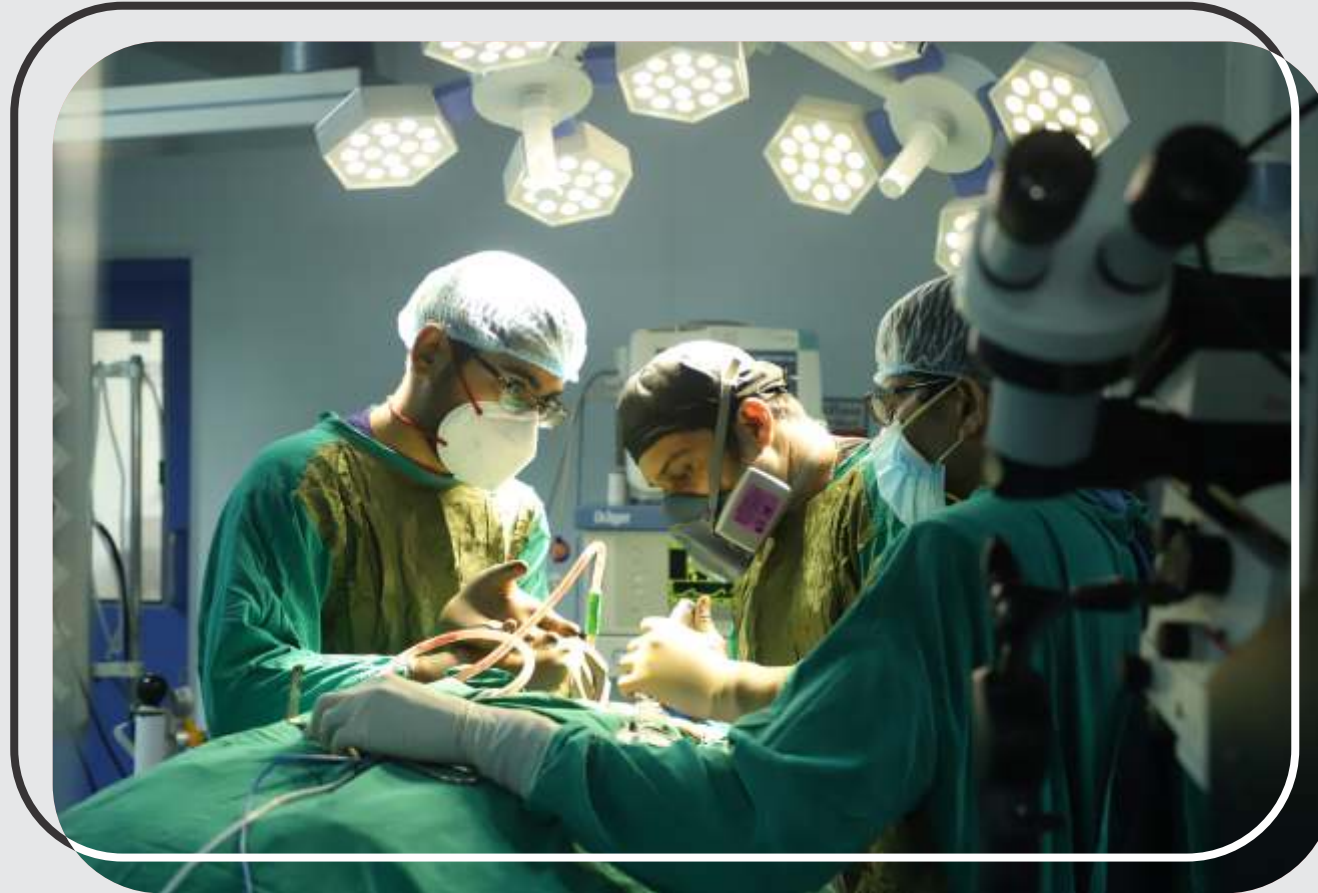

Odontoid Screw Fixation Surgery (preserving range of movement) in a young male patient for odontoid fracture done successfully at Parul Sevashram Hospital