

#SUCCESSIONARY

A rare case of Right Renal artery stenosis in young male due to Focal FMD treated with Renal Angioplasty

Department of Cardiology

A male patient aged 32 years with recently detected systemic uncontrolled hypertension (BP 190/110 mmHg) & on high doses of 4 anti hypertensive drugs visited Parul Sevashram Hospital for further evaluation. Our expert nephrologist and cardiologist diagnosed the patient with Right Renal Artery Stenosis after his Renal angiography (etiology - focal fibromuscular dysplasia).

Angioplasty for right renal artery stenosis was performed by our team of Cardiologist followed by uneventful postoperative stay.

Post Surgery, the patient was happy to have his medications reduced (to only 2 anti-hypertensive drugs) and controlled Blood Pressure.

Parul[®] Sevashram Hospital



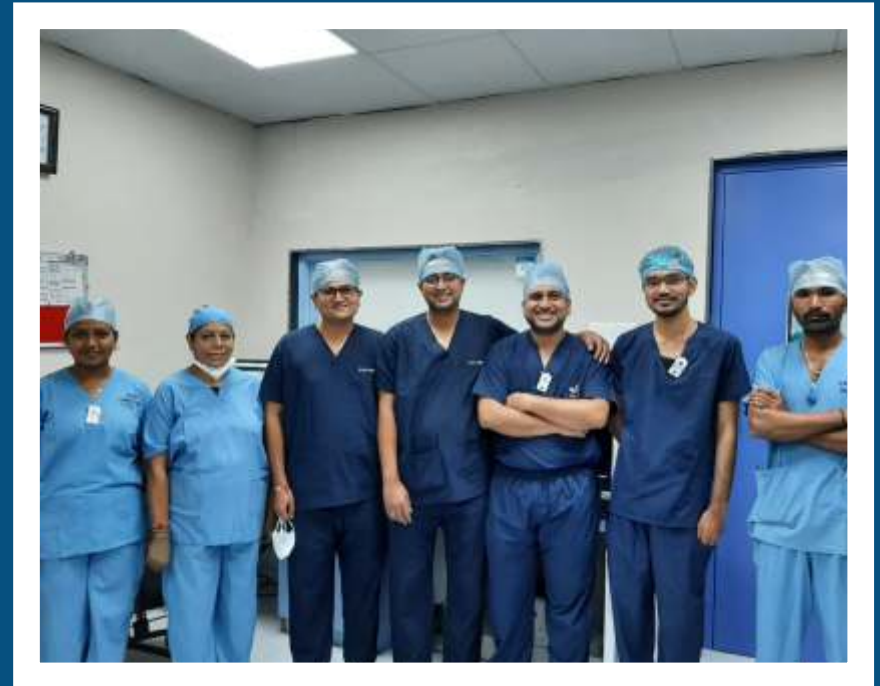

Cardiologist :

Dr Sanket Saraiya

Dr Anant Agrawal

Nephrologist :

Dr Soham Gohil

Dr Hardik Gajera